

ATTACHMENT 1: Photo of Activities



Dr. Luc Janssens, President of LRF with mobile team
Traveling to villages of the Mekong riverside by speed boat



Dr. Luc Janssens is walking to the speed boat
Going down from LuangTong village to river bank



Dr. Luc Janssens at LuangTong village



Living condition of people
At LuangTong village

Teamwork

The teamwork has lunch at Kham village school



Control and prevention of blindness in schools



Student vision test by Snellen Chart
By Ajee, Ophthalmic nurse



Providing educational supplies to school children
At Kham Primary School

Control and prevention of blindness of children in schools



Dr. Phetsamone is disseminating knowledge on eye health and prevention of eye injury by poster
At Kham Primary Schools

Poster for the prevention of eye injury

ຕ້ອງລະມັດລະວັງ
ແລະ ປ້ອງກັນອຸບັດເຫດທາງຕາໃຫ້ແກ່ເດັກ

ຢ່າແນຂອງມີຄົມ ຫຼື ຍິ່ງສິ່ງຂອງ
ເຊິ່ງຫນ້າໃຜຄົນຫນຶ່ງ

ຢູ່ຫ່າງໄກຈາກຫມາກກະໂພກ

ຫ້າມແກ່ວງ ຫຼື ຈັບຂອງມີຄົມແລ່ນ
ເປັນຕົ້ນແມ່ນ ມິດ, ສໍດໍາ ຫຼື ມິດແຊມ

ໃສ່ແວ່ນຕາ ເພື່ອປ້ອງກັນການກະທົບຕໍ່ຕາ

ສະໜັບສະໜູນໂດຍ: ມູນນິທິ ມື້ນຳສູງສະພາບລາວ

Eye examination



Visual acuity test for patients by Snellen Chart
At Saysana Health Center By Mr. Bouksy, Ophthalmic nurse



Eye patients registering and waiting to be examined
At Saysana Health Center

Refraction error service and donation of glasses



Older patients are checked for refraction error with handheld autorefractor (Qwicksee Free)
by Dr. Luc Janssens and Ms. Khamman



Old people at the village are happy to have received glasses with good vision
Provided by Dr. Luc Janssens

Refraction error service and donation of glasses



**An older man is happy to do his work with good vision
After receiving new glasses**

Intra and post-operative cataract surgery



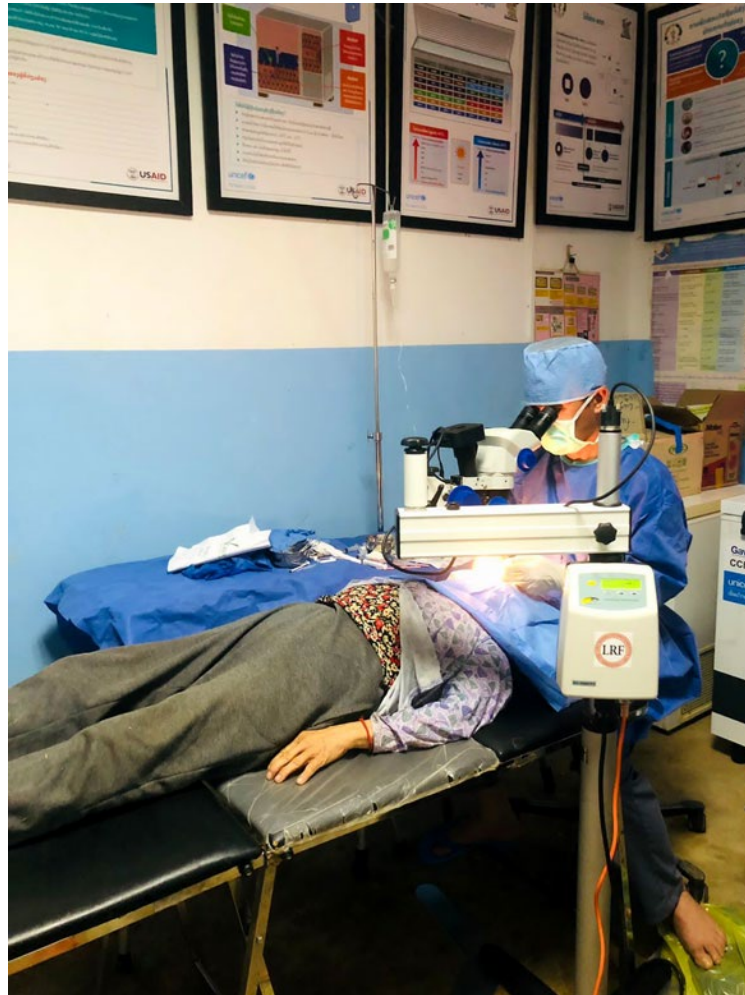

**Cataract surgery using MSICS technique at Saysana Health Center
by Dr. Phetsamone**



**Patients and teamwork post surgery on the 1s day
at Pakbeng District Hospital**

Congenital cataract surgery



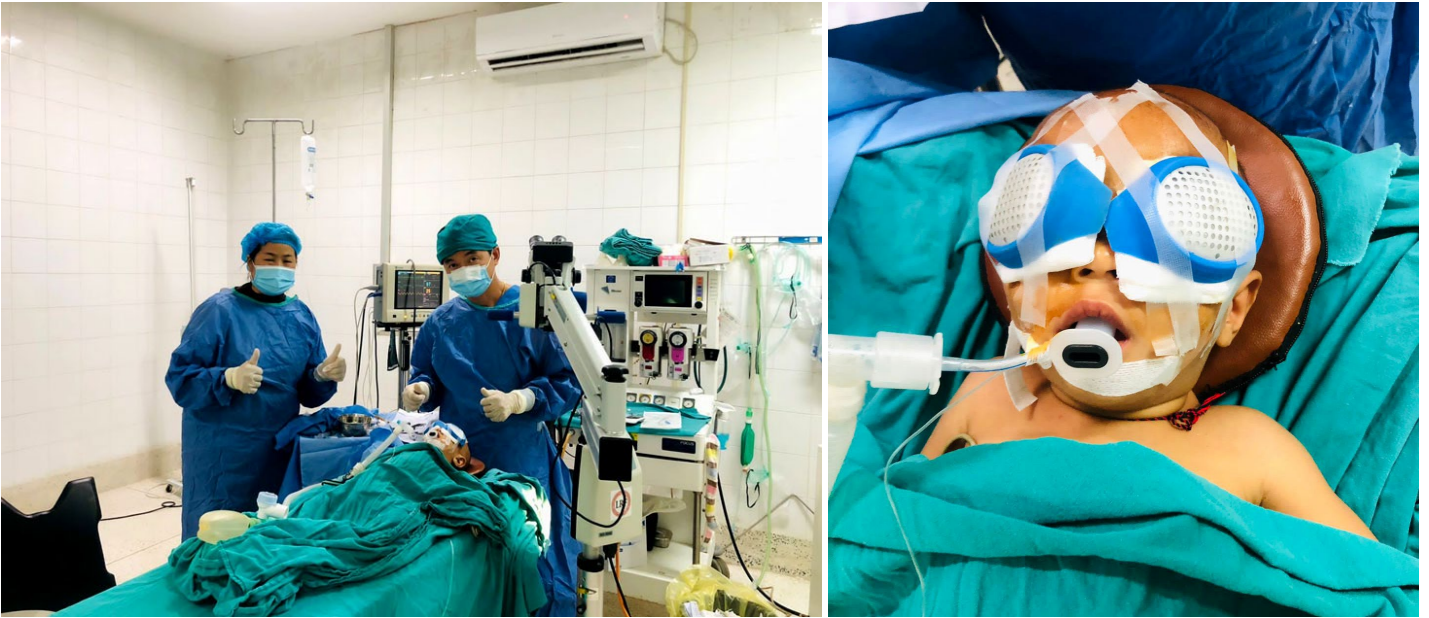

Congenital Cataract Surgery Both Eye at Oudomxay Provincial Hospital, by Dr. Phetsamone and Dr. Ms. Sengla Supported by LRF



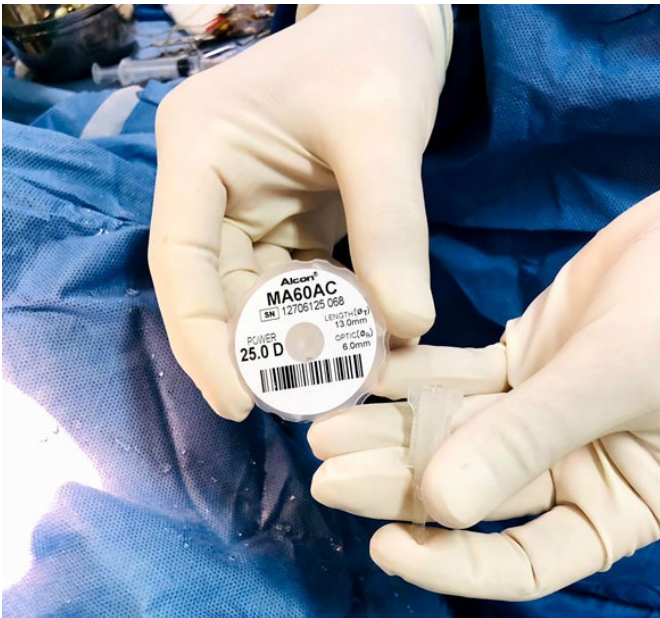

Implant Intraocular lens by Alcon Acrysof Lens



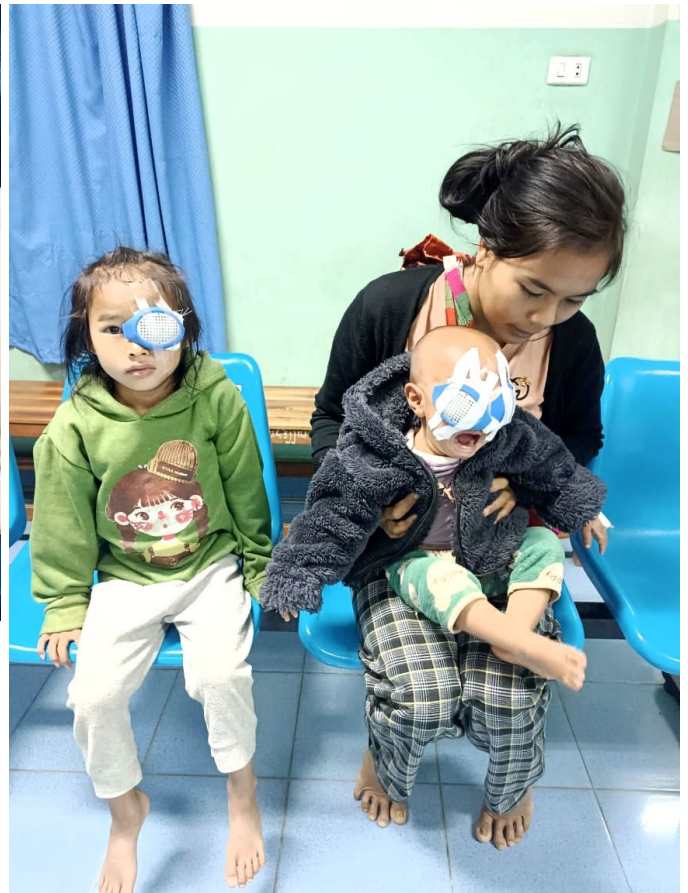

A girl and a boy with congenital cataract post surgery on 1st day