

## ATTACHMENT 1: Photo of Activities

### REGISTRATION



**Patients registering and waiting to be examined, many ethnic groups  
at Samphan district hospital**



**Children with mothers Akha, Museu ethnic waiting to be examined  
at Mai district hospital**



**Akha, Museu ethnic waiting to be examined  
at Bountai and Samphan district hospitals**



## DENTAL CARE



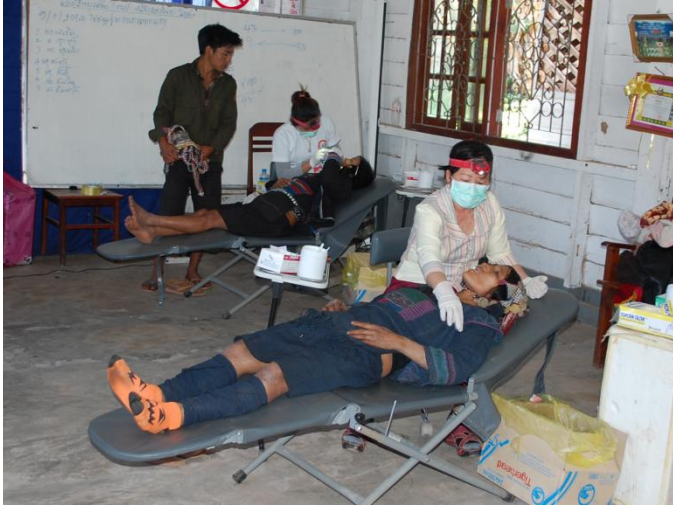

**Dental patients (Ekor women) are having tooth extracted, dental cleaning and repair  
by Dr. L. Phongsavan, and Dr. S. Vongprachit dentists**



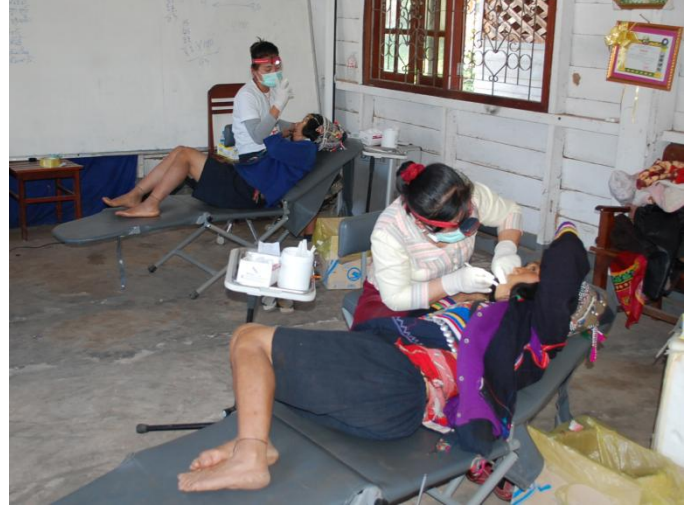

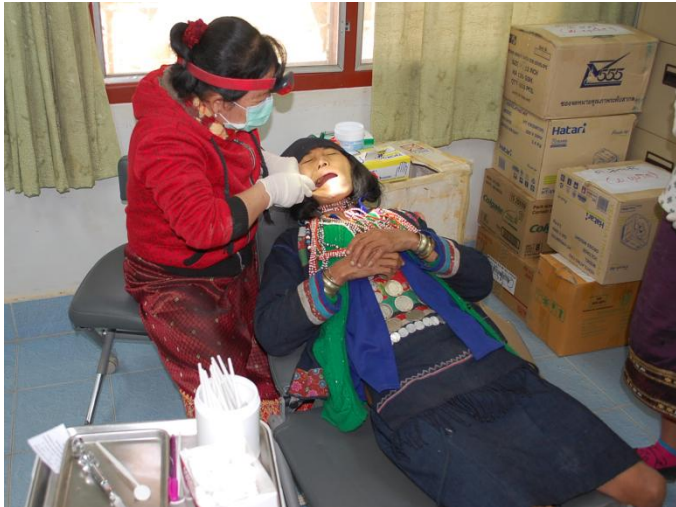

**Dental patient (Ekor woman) is examined and treated  
by Dr. L. Phongsavan, dentist**



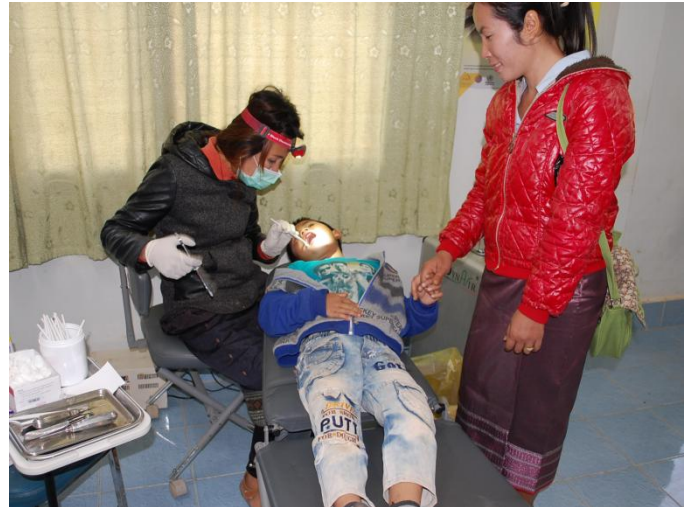

**Dental patient (a boy) is examined and treated  
by Dr. S. Vongprachit, dentist**



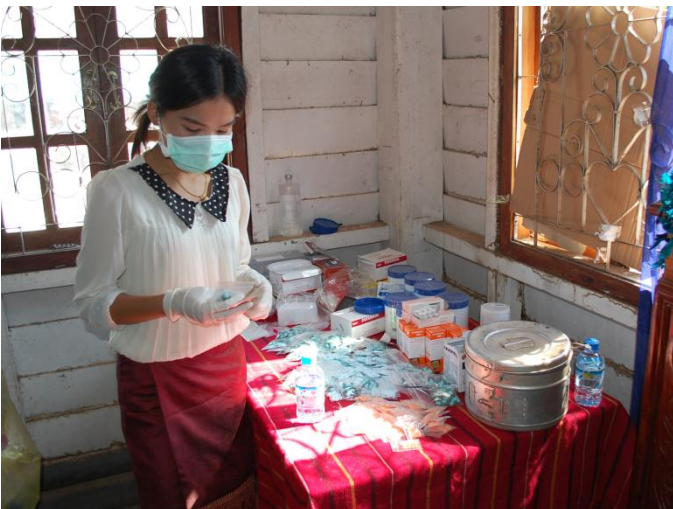

**Some medicine and some equipment for dental care**



## E.N.T CARE



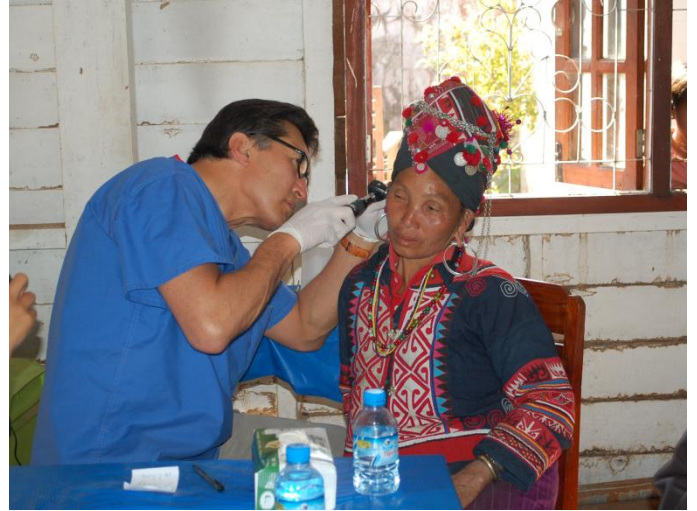

**E.N.T patients(Ekor women) are examined and treated  
by William McClure M.D. from USA.**



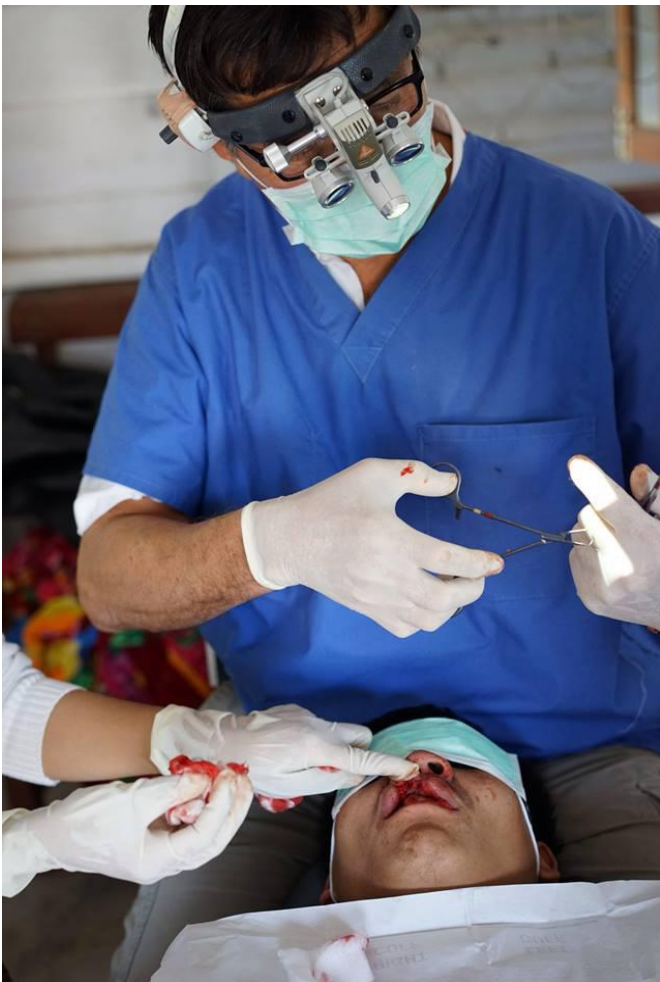

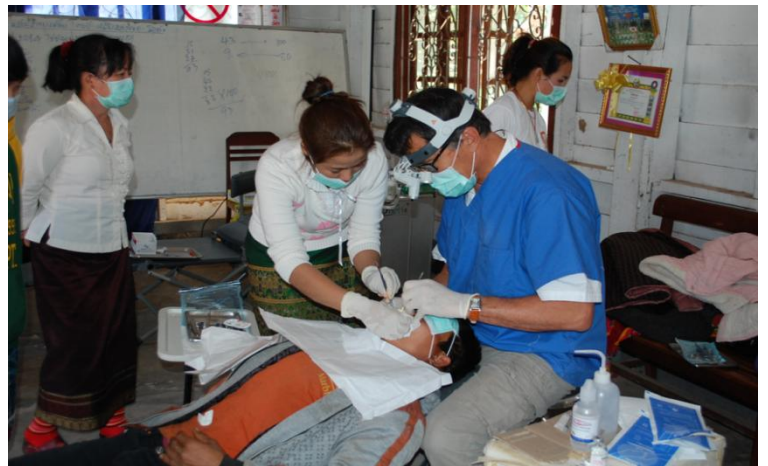

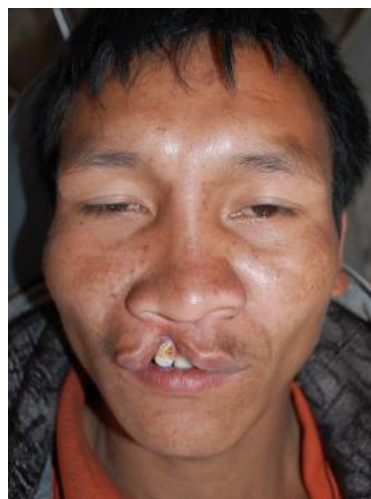

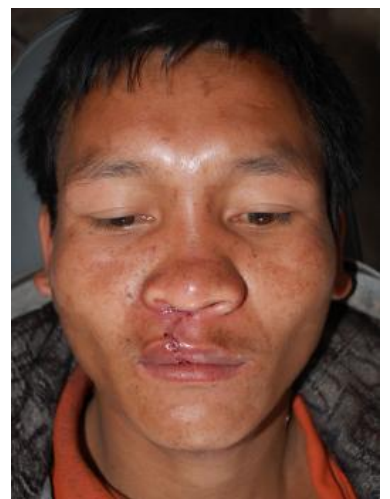

**Cleft lip surgery  
by William McClure M.D. from USA and Dr. S. Laoseun (assistant)  
at Bountai district hospital**

**Cleft lip before and 1 hour post-surgery  
at Bountai district hospital**



## EYE CARE



**Patient is tested for visual acuity**  
by Ms. Sipa, ophthalmic nurse



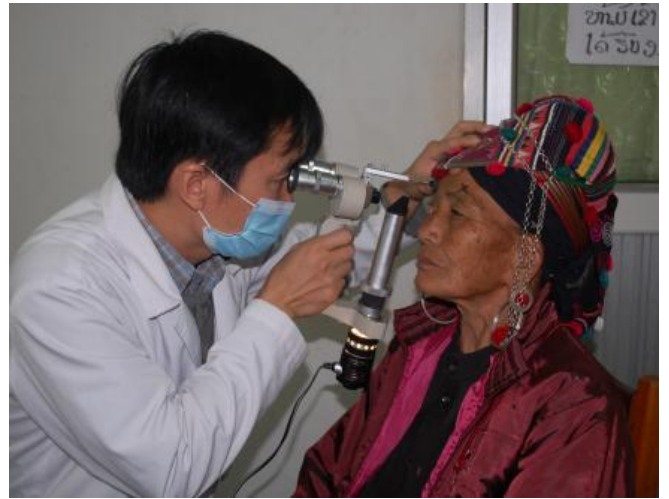

**Eye examined with mobile slit lamp**  
by Dr. Phetsamone



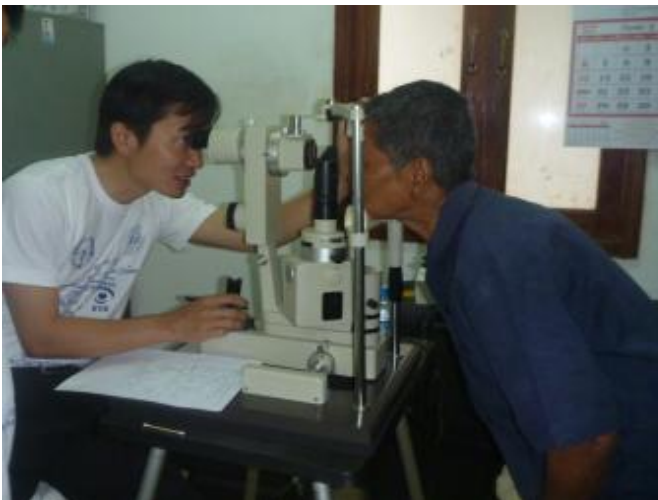

**Eye examined with mobile digital slit lamp**  
by Dr. Phetsamone



**Eye examined with Keratometer**  
by Dr. Khamphet, from Phongsaly



**Patient is checked for refraction with donated of glasses**  
by Mr. Khamtan, optometrist



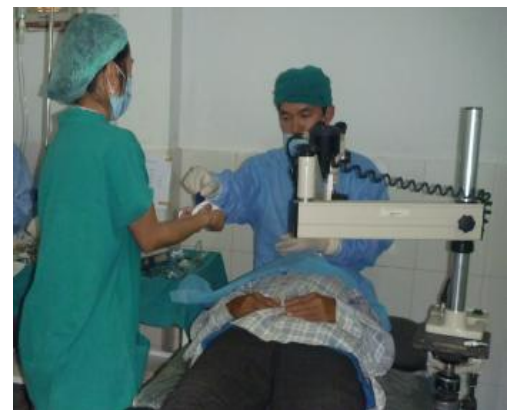

**Cataract surgery using SICS technique.**  
by Dr. Phetsamone

## INTERNAL MEDICINE CARE



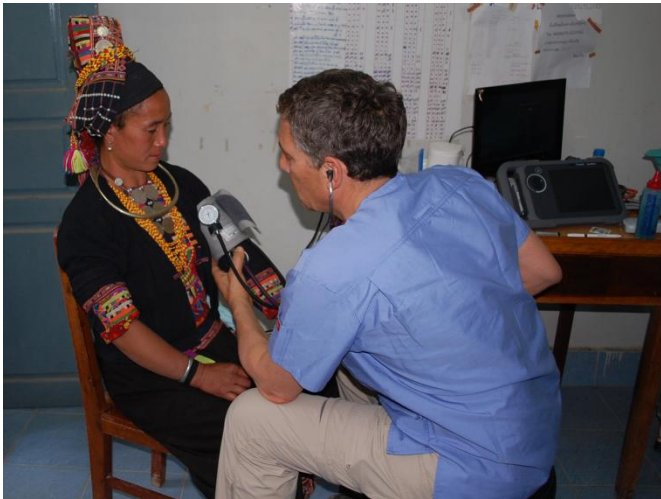

**Adult examined for blood pressure**  
*by Dr. Mark J Liponis, specialist, internal medicine*



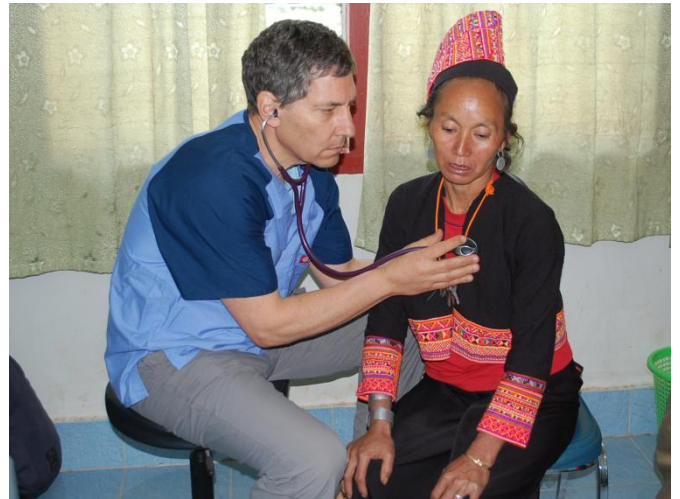

**Adult examined for heart and lung**  
*by Dr. Mark J Liponis, specialist, internal medicine*



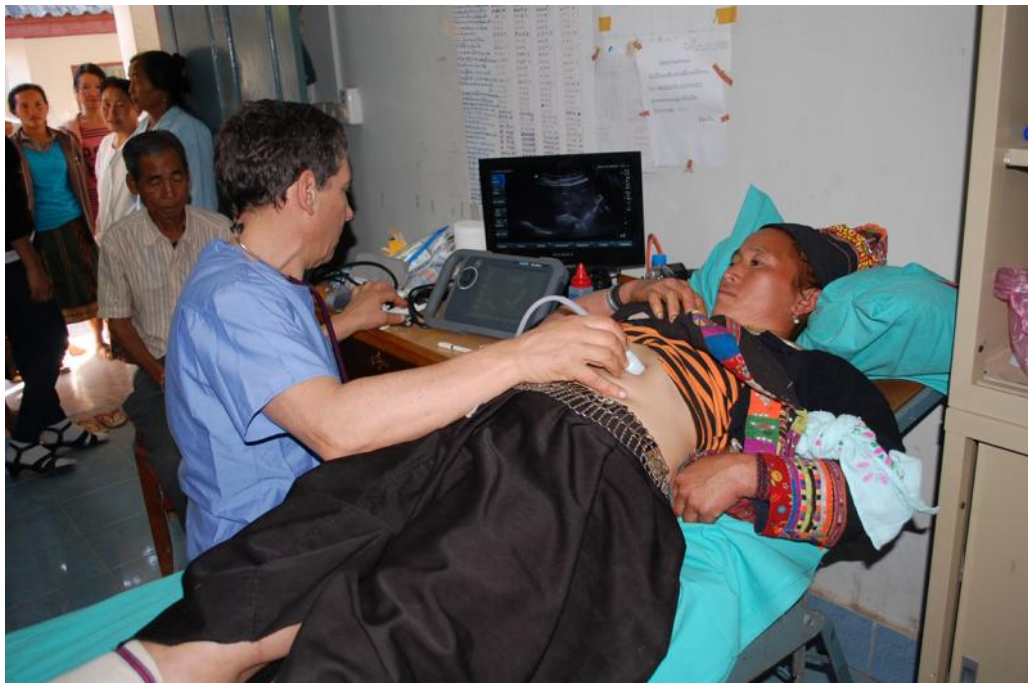

**Adult examined abdominal exam with ultrasound machine**  
*by Dr. Mark J Liponis, specialist, internal medicine*



## PEDIATRIC CARE



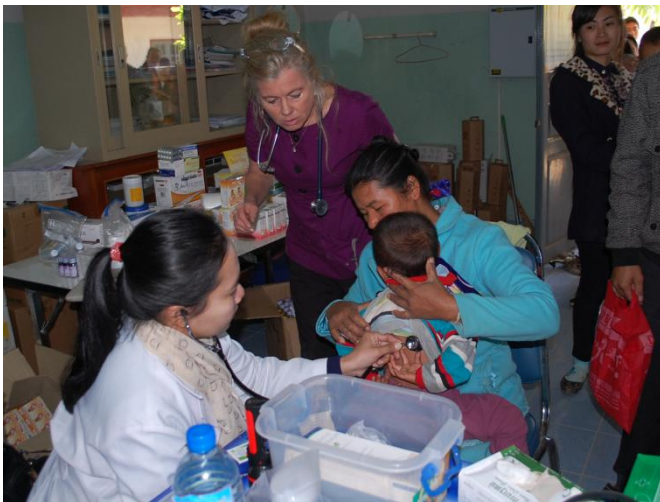

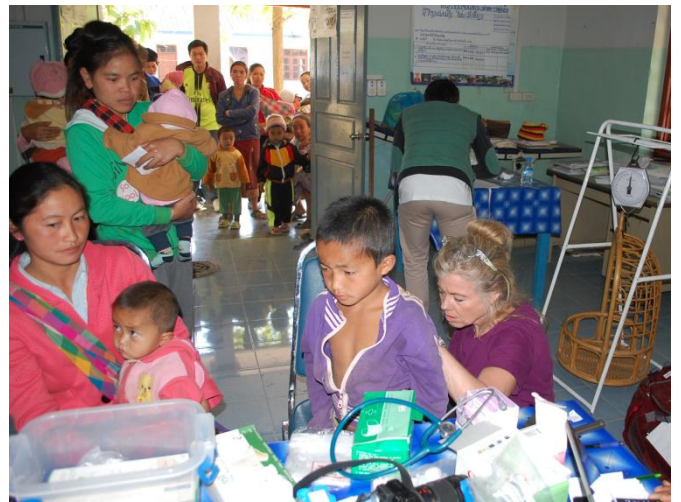

**Children examined and treated**  
*by Dr. Siobhan M McNally and Soukmany Chanthavisouk, pediatricians*



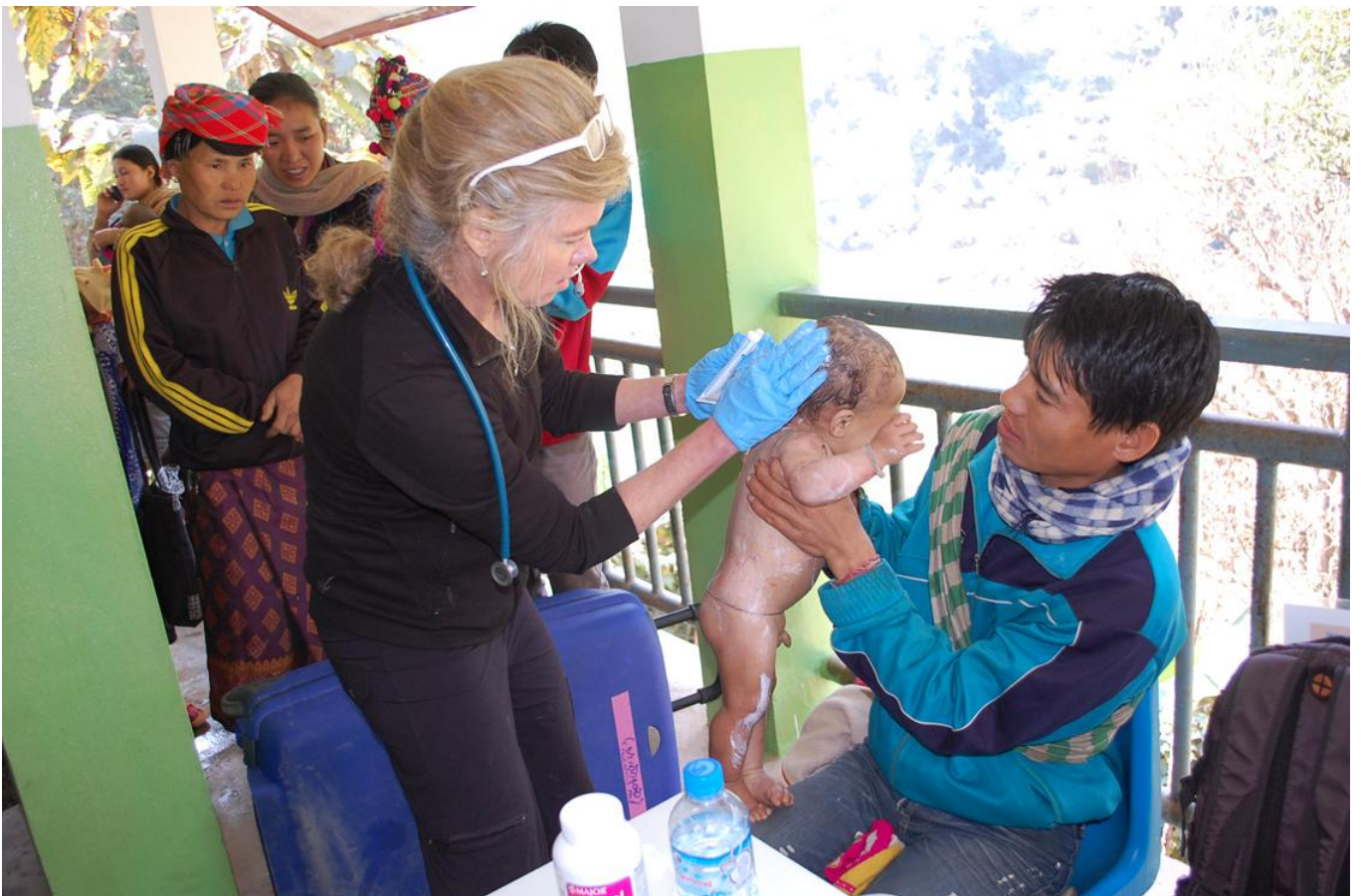

**Children examined and treated**  
*by Dr. Siobhan M McNally, pediatricians*

## EXPECTANT MOTHER CARE



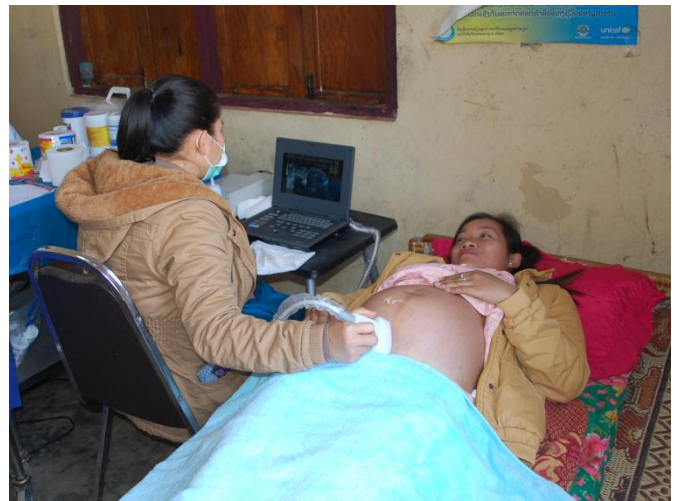

**Expectant mother examined with ultrasound machine**  
*by Dr. Vanpheng, gynecologist from ODX and Dr. Chansone, radiologist from Phongsaly*





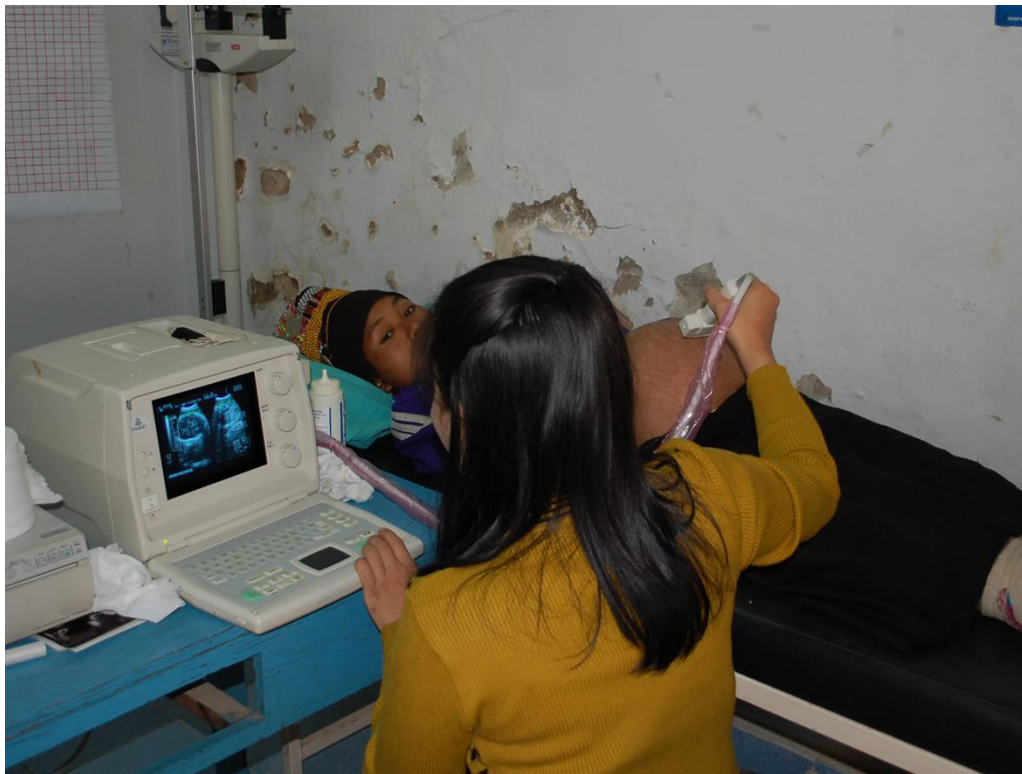

## CHILD CARE AT PRIMARY SCHOOL



**Dr. Luc and students, at primary school (Akha school)**



**Dr. Luc and students, at primary school (Leua school)**



**Application of fluoride varnish at primary school  
(Bountai district)  
by Ms. Emma**



**Application of fluoride varnish at primary school  
(Bountai district)  
by Dr. Somphat, Yan and Chris**



**Students, at primary school (Akha school)**



**LRF donated toothbrushes, toothpaste and  
educational materials to children  
at Akha primary schools in Bountai district.  
Received by director and teachers of primary schools.**



## HUMAN RESOURCE DEVELOPMENT



**Dr. Luc Janssens donated medical equipment**  
*to Mai district hospital*



**Dr. Luc Janssens donated ultrasound machine**  
*to Samphan district hospital*



**Dr. Luc Janssens donated ultrasound machine**  
*to Phongsaly provincial hospital*



**Dr. Luc Janssens donated ultrasound machine**  
*to Oudomxay provincial hospital*



**Dr. Luc Janssens donated medical supplies**  
*to Sanomai health center, Bountai district*



**Dr. Luc Janssens donated medical supplies**  
*to Muchikang health center, Mai district*



## INFRASTRUCTURE DEVELOPMENT



**Dr. Luc Janssens is teaching Lao local staff**  
*How to set up and maintain donated ultrasound machine and some medical equipment at Samphan district hospital*



**Dr. Luc Janssens and Dr. Vanpheng are teaching Lao local staff**  
*How to use donated ultrasound machine at Samphan district hospital*



**Dr. Luc Janssens is teaching Lao local staff**  
*How to use donated equipment for expectant mother and pediatric care at Mai district hospital*



**Dr. Luc Janssens is teaching Dr. Chansone from Phongsaly**  
*How to use donated ultrasound machine*





## REHABILITATION CARE



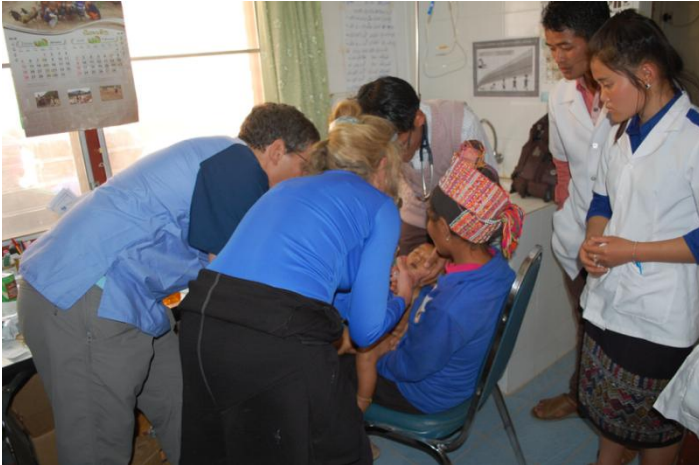

**Dr. Mark J Liponis, Dr. Siobhan M McNally and Dr. Somphat**  
Cared for a baby with severe pneumonia, bronchitis with sepsis  
which required oxygen and albuterol nebulizer treatments.



**Recovery, first day post-treatment**



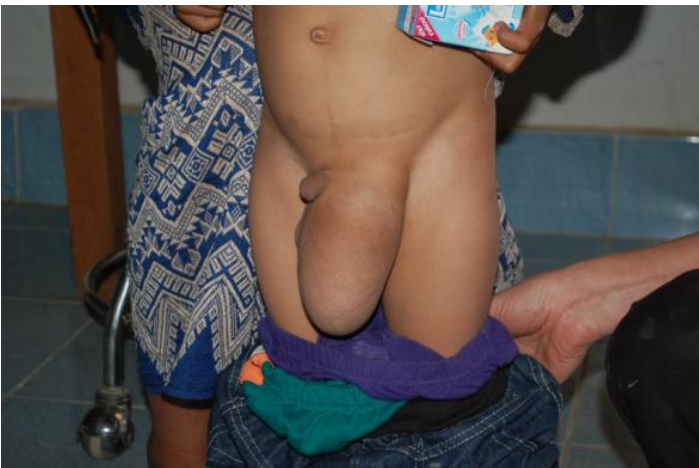

**A boy, 3 years with inguinal hernia**  
Registered to do surgery in May at Oudomxay hospital



**A woman pregnant with an anencephaly**  
referred to Oudomxay provincial hospital for treatment  
supported by LRF.



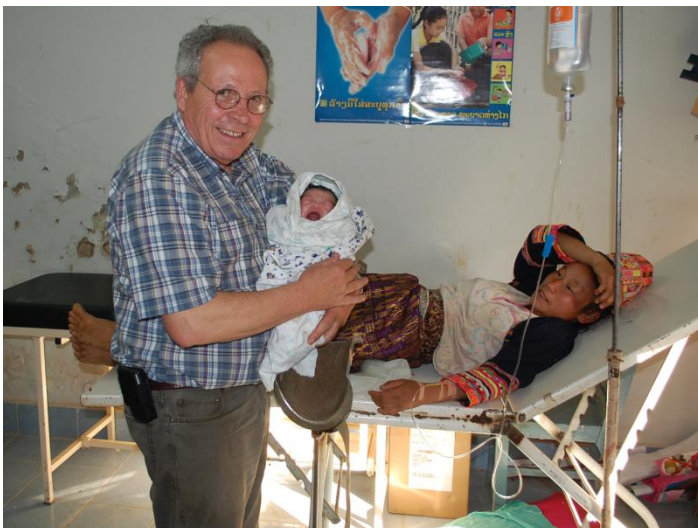

**Dr. Luc Janssens**  
take care of baby just born



## OTHER ACTIVITY

**Basy festival for teamwork at the end of mission**  
*At Dr. Phetsamone's family*

