ATTACHMENT 1: PHOTO OF ACTIVITIES



Thai team with medical supplies
At LuangPrabang International Airport



Thai-LRF team with medical supplies At LuangPrabang International Airport



Waiting/registration Room

Examination Room

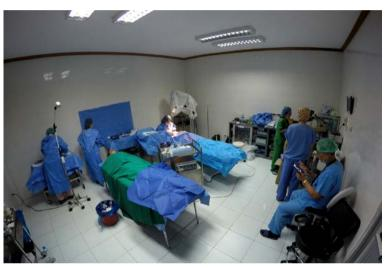

Operation Room (1) For local anesthesia

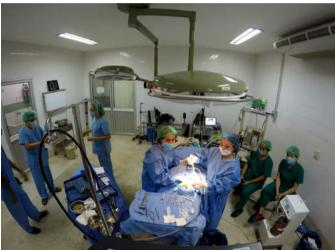

Operation Room (2) For general anesthesia

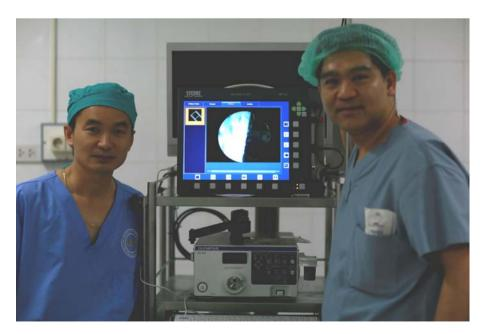

Dr. Phetsamone and Dr. Nattawut *With endoscope DCR machine*



Patients's eye examined before surgery By Dr. NW. Wanumkarng



Patients's eye examined before surgery By Dr. Sarinee Juntipwong



Patient photographed before surgery
By Dr. NW. Wanumkarng



A man with medial canthal avulsion by pig bite is advised of surgical technique proposed and probable outcome

By: Dr. NW. Wanumkarng,

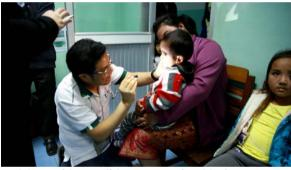

A boy with uperlid cyst examined before surgery By Dr. Thanakrit Chintavorn

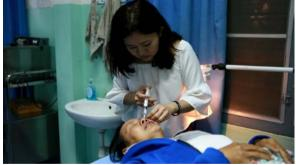

A woman with NLDO in irrigation tested before surgery By Dr. Nareerat Kasemsook



A boy with orbital tumor is examined and advised By Dr. NW. Wanumkarng



Dr. Nareerat, Dr. Pinita, Dr. Aree and Dr. Chatchai are discussing surgical schedule

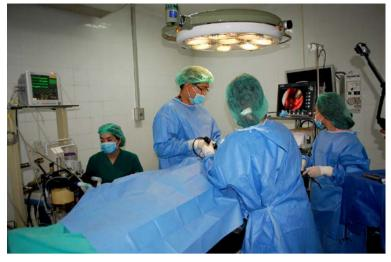

Endo DCR By Dr. NW. Wanumkarng

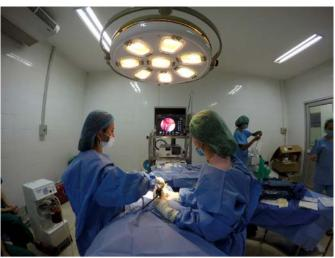

Endo DCRBy Dr. Nareerat Kasemsook

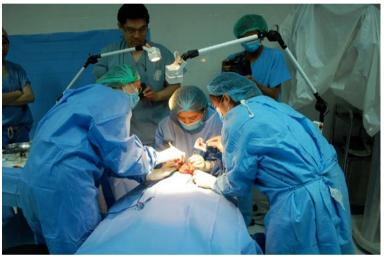

Severe eyebrow mass excision with full-thickness skin graft By: Dr. Aree and 2 assistants

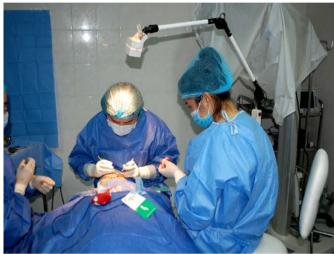

Patient's eyelid reconstruction By Dr. Aree and Dr. Sengla

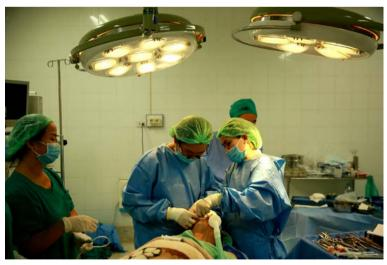

Eye patching after medial canthal reconstruction By: Dr. NW. Wanumkarng, Dr. Sarinee Juntipwong and 1 assistant

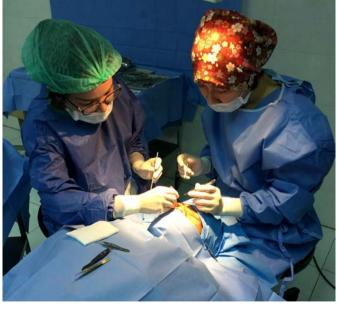

External DCRBy: Dr. Pinita and Dr. Chatchai

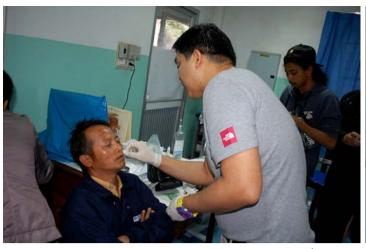

Lagophthalmos with tarsal loss, post-surgery 1st day

Examined by Dr. NW. Wanumkarng



DCR patients, post-surgery 1st day Examined by Dr. Aree



Patients, post-surgery 1st day and teamwork



6 DCR patients, post-surgery 2 months



Dr. Phetsamone; Dr. Luc and Dr. Nattawut Sealing agreement to cooperate to help Lao People for the next mission



Young and Older ophthalmologists Always ready to help poor patients



Taking a break to photograph in the rain Dr. Luc Janssens & Dr. NW. Wanumkarng